



Pierre FAJADET

H, 56 ans

Cl: dyspnée, douleur latéro-thoracique droite

Hyperthermie







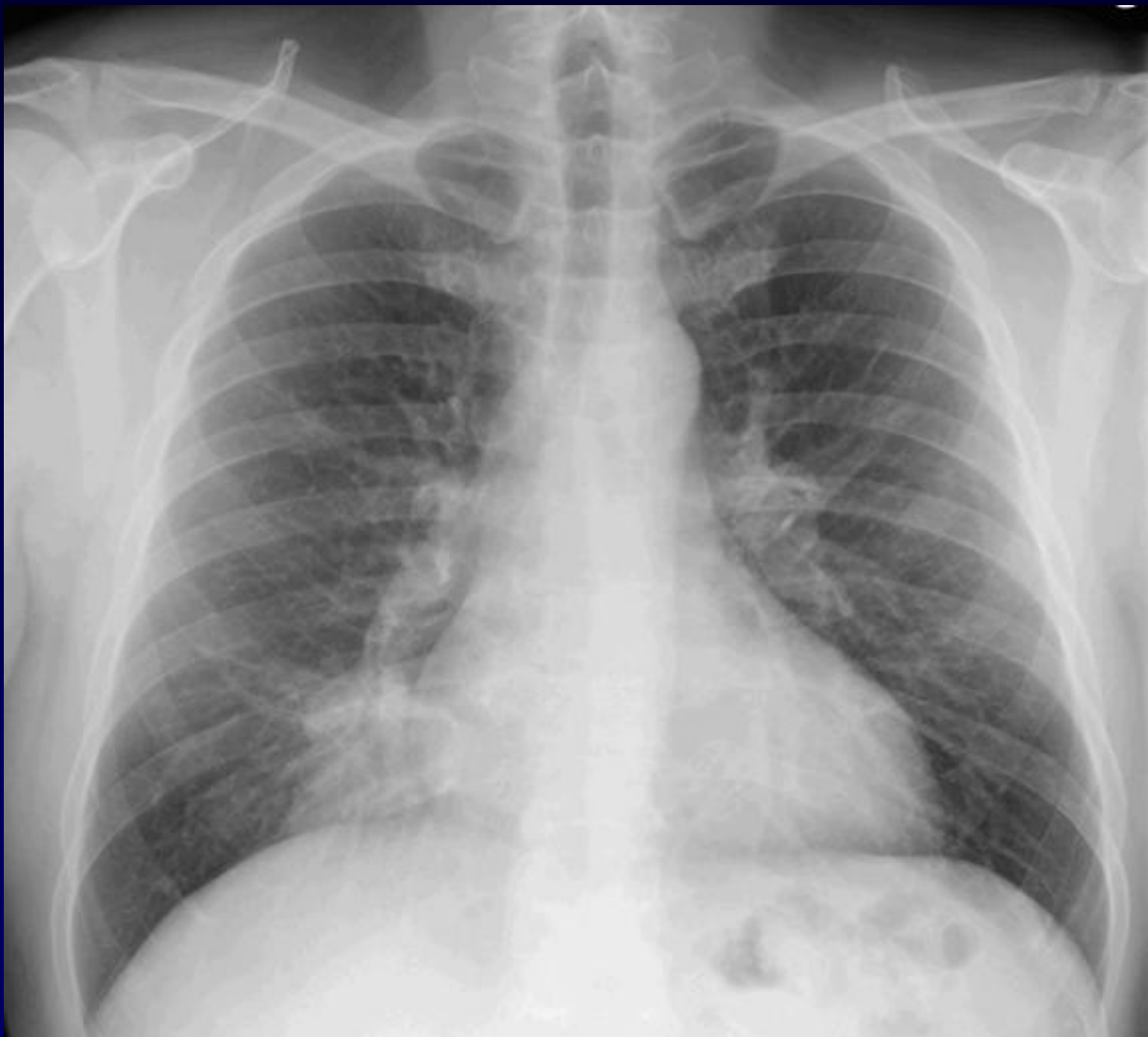

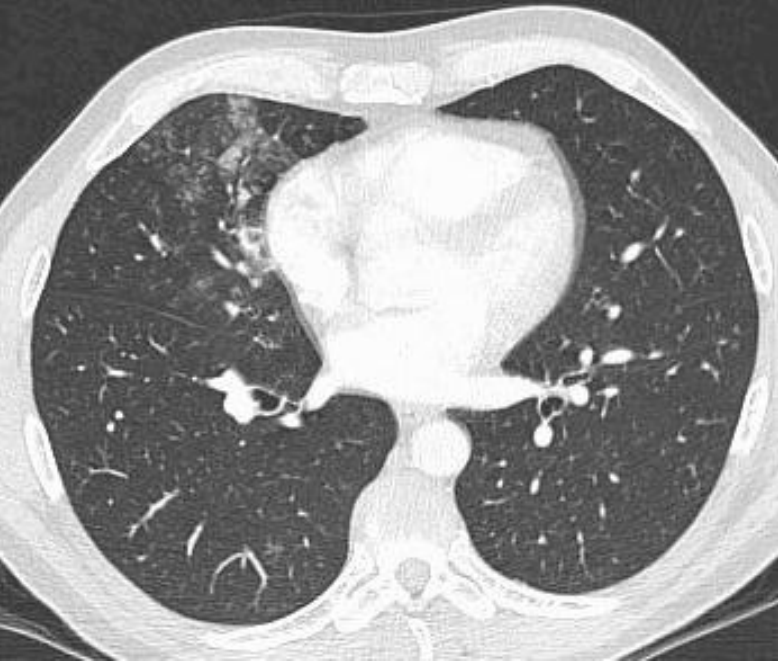

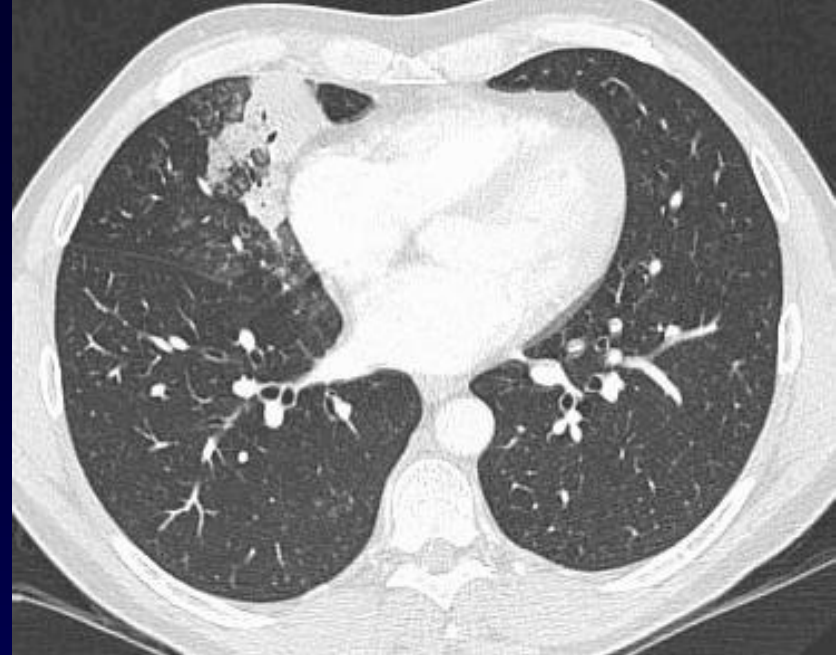

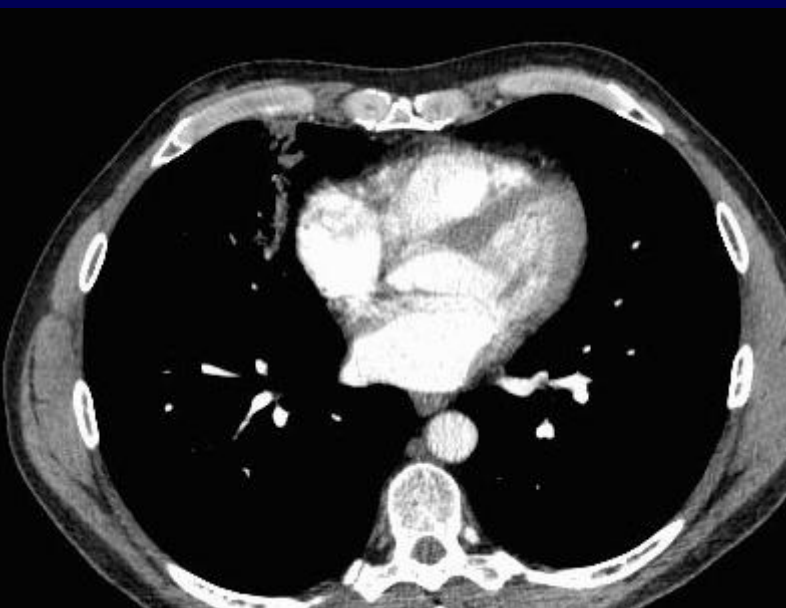

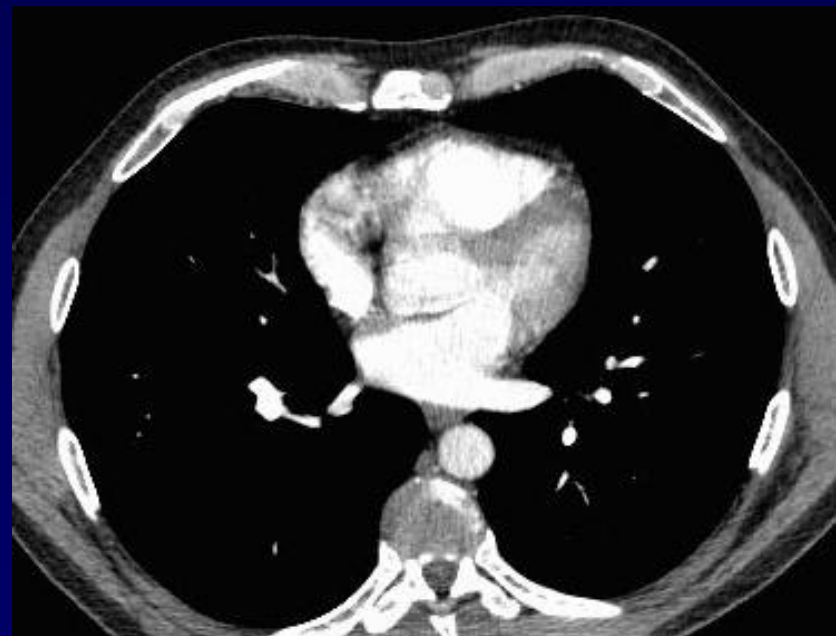

TDM 2 mois après: bio Nle



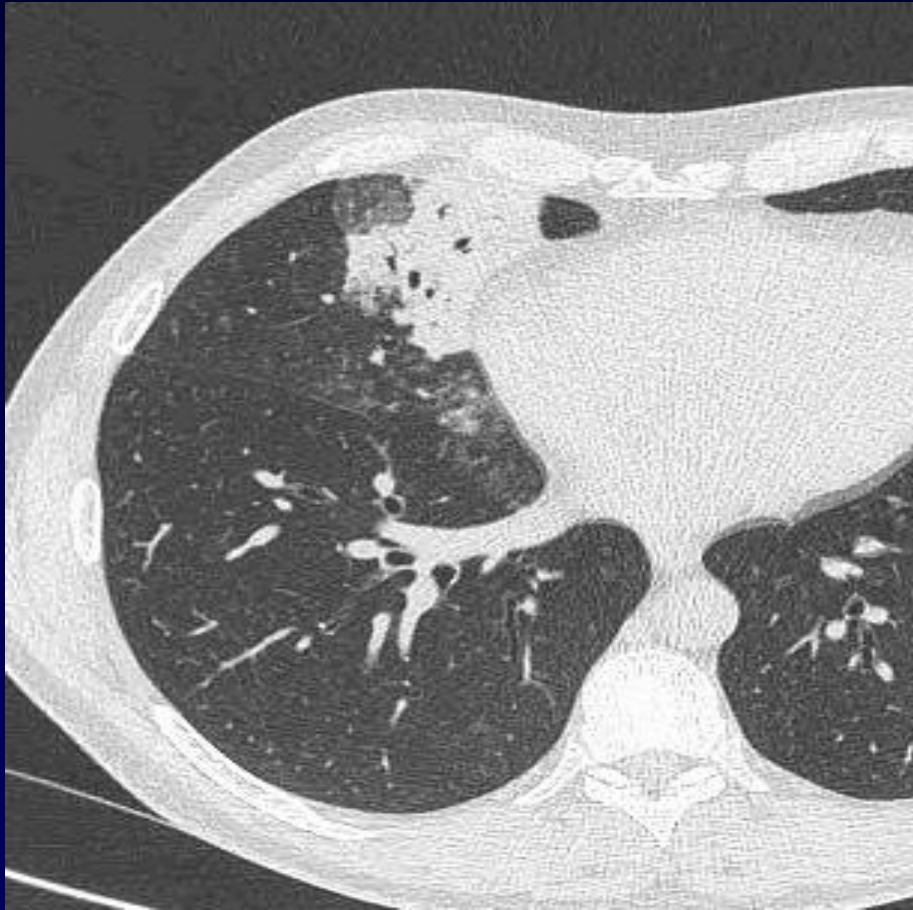

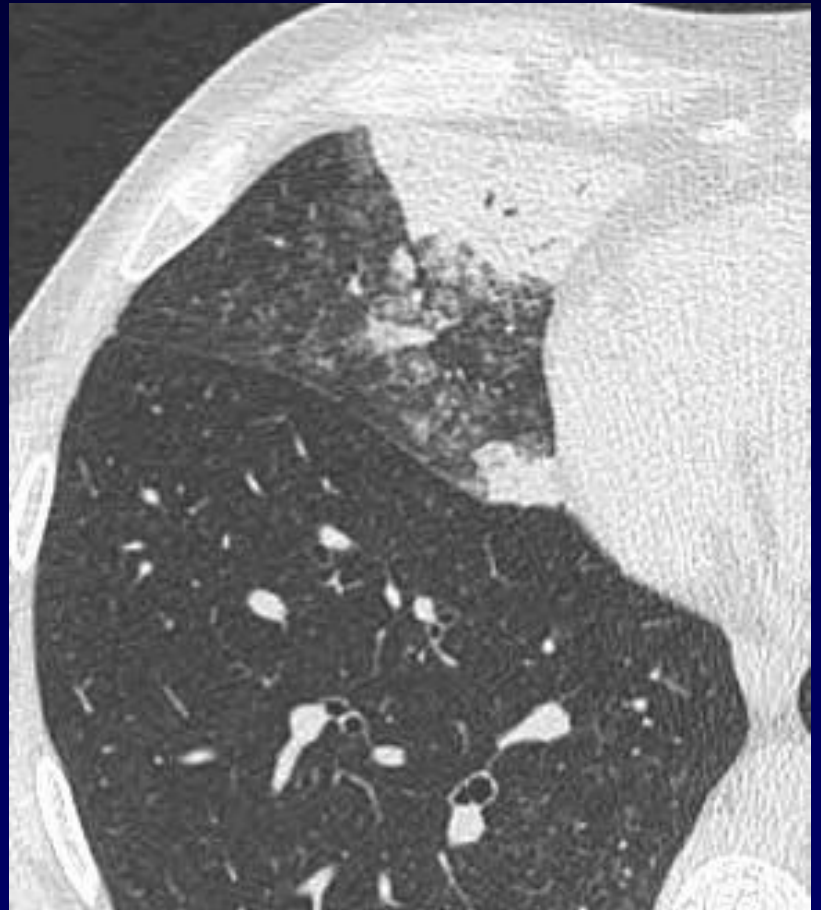

Diagnostic ?



Fibroscopie avec LBA et biopsies

Quelques cellules carcinomateuses





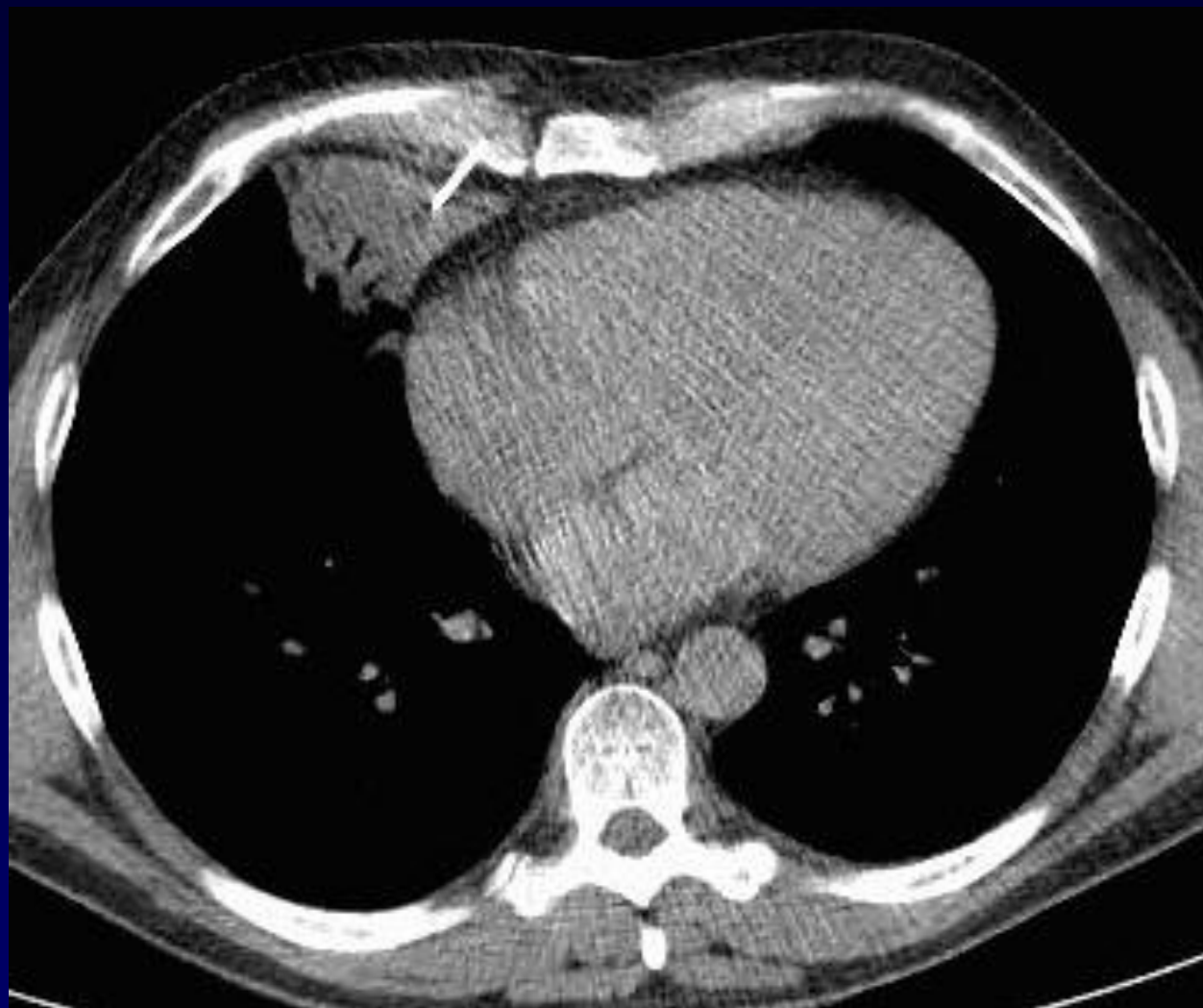

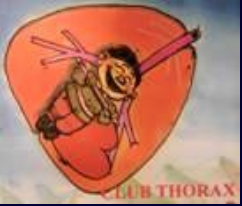

Adénocarcinome papillaire

